Gracilis
Sartorius

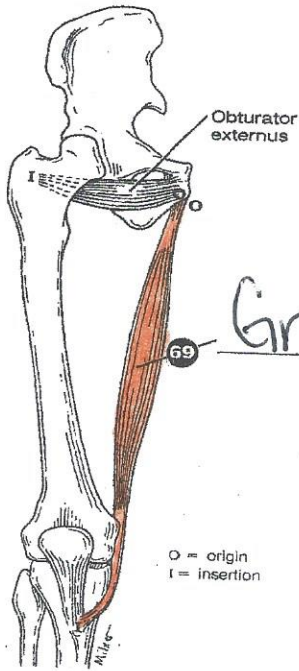

Gracilis

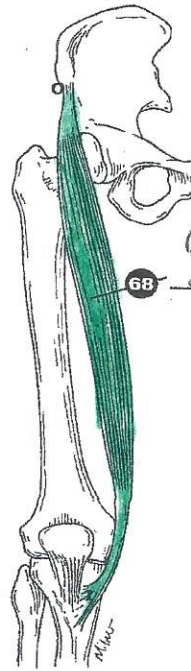

Sartorius

Rectus femoris
Vastus lateralis



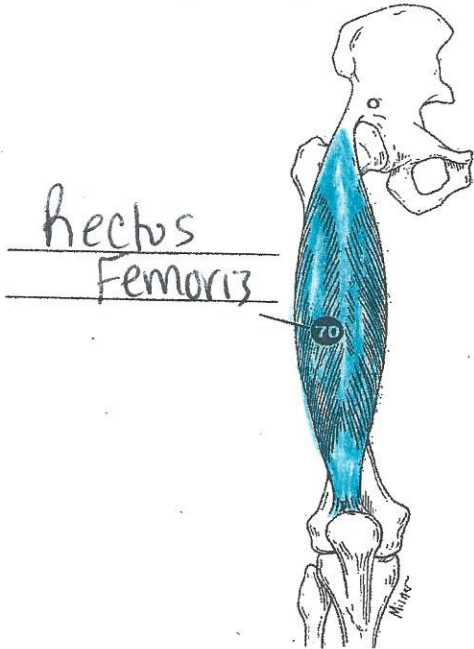

Rectus
Femoris



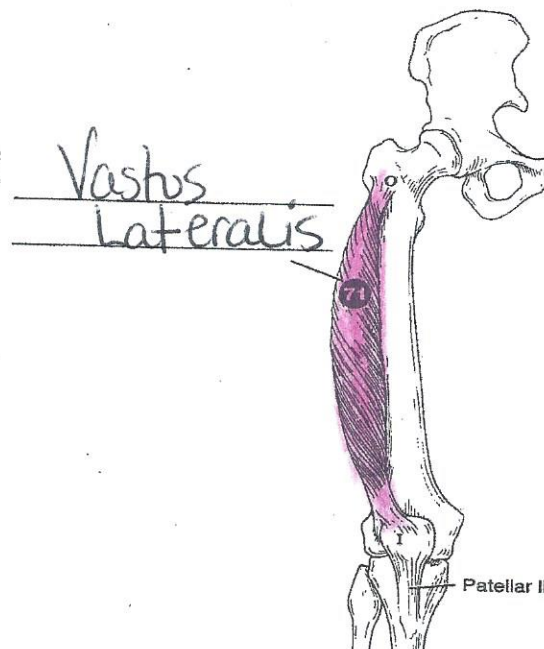

Vastus
Lateralis

Patellar ligament